





Letter to the Editor

Karnataka Paediatric Journal



Focal areas of signal intensity in neurofibromatosis type 1(NF1)

Vykuntaraju K. Gowda¹, Uddhava V. Kinhal¹, Varunvenkat M. Srinivasan², Jitender Saini³

Departments of ¹Pediatric Neurology, ²Clinical Genetics, Indira Gandhi Institute of Child Health, ³Department of Neuroradiology and Intervention, National Institute of Mental Health and Neuro-Sciences, Bengaluru, Karnataka, India.

*Corresponding author:

Dear Editor,

A 5-year-old girl presented with developmental delay and skin lesion with a history of similar skin lesions in her paternal grandmother. On examination, a child was hyperactive; multiple

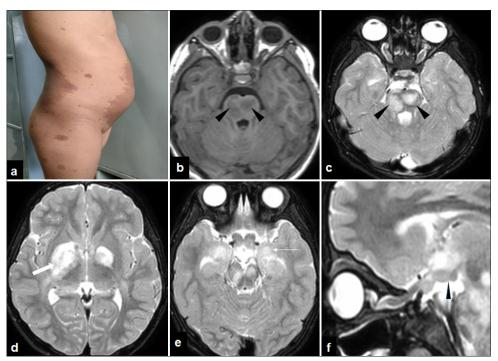

Figure 1: (a) Clinical photograph of child showing multiple café-au lait macules, well circumscribed, dark brown pigmented skin lesions with sizes ranging from sub centimetric to largest one encircling back, left side of trunk and abdomen measuring about 20 cm. (b) Magnetic resonance imaging of axial T1-weighted images of the brain showing multiple hypointense areas in the midbrain (black arrow heads). (c) Axial T2-weighted (T2W) images of brain show multiple focal hyperintense lesions at brain stem (black arrow heads), (d) bilateral lentiform nucleus (thick white arrow) and (e) medial temporal lobes (thin white arrow). (f) Sagittal T2W images of brain and orbit shows thickened optic nerves, chiasma, and proximal optic tracts (black arrowhead) arrowhead iso- to hypointense to brain parenchyma.

This is an open-access article distributed under the terms of the Creative Commons Attribution-Non Commercial-Share Alike 4.0 License, which allows others to remix, transform, and build upon the work non-commercially, as long as the author is credited and the new creations are licensed under the identical terms. ©2025 Published by Scientific Scholar on behalf of Karnataka Paediatric Journal

Karnataka Paediatric Journal • Volume 40 • Issue 1 • January-March 2025 | 38

Vykuntaraju K. Gowda, Department of Pediatric Neurology, Indira Gandhi Institute of Child Health, Bengaluru, Karnataka, India.

drknvraju08@gmail.com

Received: 20 October 2024 Accepted: 21 November 2024 Epub Ahead of Print: 31 December 2024 Published: 22 March 2025

DOI 10.25259/KPJ_40_2024

Quick Response Code:



café-au lait macules with sizes ranging from subcentimetric to the largest one encircling the back, the left side of the trunk, and the abdomen measuring about 20 cm are shown [Figure 1a]. Lisch nodules in the iris of the right eye were noted. Magnetic resonance imaging of the brain showed multiple hypointense areas on T1-weighted images [Figure 1b] and hyperintensities on T2-weighted (T2W) images [Figure 1c-e] in the midbrain, bilateral lentiform nucleus, and medial temporal lobes. Sagittal T2W images of the brain and orbit [Figure 1f] showed thickened bilateral optic nerves, chiasma, and proximal optic tracts iso- to hypointense to brain parenchyma. An autosomal dominant, pathogenic frameshift deletion mutation of neurofibromatosis type 1 (*NF1*) gene at exon 12 was detected, confirming the diagnosis of NF1.

The common neuroimaging feature noted in NF1 includes focal areas of signal intensity (FASI). The FASIs include T2 WI and fluid-attenuated inversion recovery hyperintensities with T1 iso/mild hyperintensities with no mass effect/ enhancements.^[1] The differential diagnosis considered was demyelinating disorder and brain tumours. The demyelinating lesions are smaller than FASIs and show mass effect/surrounding oedema.^[2] Tumours may be considered if the lesions show both clinical and radiological progression, mass effect, and magnetic resonance spectroscopy shows choline peak.^[3] To differentiate FASI from optic glioma following points are to be considered: in FASI, no mass effect and contrast enhancement are seen compared to optic glioma. FASI is more commonly seen in optic chiasma and optic tract, and gliomas can be seen in the intraorbital part of the optic nerve as well as the optic chiasma and tracts.

Ethical approval: Institutional Review Board approval is not required.

Declaration of patient consent: The authors certify that they have obtained all appropriate patient consent.

Financial support and sponsorship: Nil.

Conflicts of interest: There are no conflicts of interest.

Use of artificial intelligence (AI)-assisted technology for manuscript preparation: The authors confirm that there was no use of artificial intelligence (AI)-assisted technology for assisting in the writing or editing of the manuscript and no images were manipulated using AI.

REFERENCES

- Rodriguez D, Young Poussaint T. Neuroimaging findings in neurofibromatosis type 1 and 2. Neuroimaging Clin N Am 2004;14:149-70, vii.
- Ferner RE, Chaudhuri R, Bingham J, Cox T, Hughes RA. MRI in neurofibromatosis 1. The nature and evolution of increased intensity T2-weighted lesions and their relationship to intellectual impairment. J Neurol Neurosurg Psychiatry 1993;56:492-5.
- 3. Imamura A, Matsuo N, Okuda M, Morita H, Iwata M, Yamazaki Y, *et al.* Serial MR imaging and 1H-MR spectroscopy of unidentified bright objects in a case of neurofibromatosis type 1. Brain Dev 2005;27:595-7.

How to cite this article: Gowda VK, Kinhal UV, Srinivasan VM, Saini J. Focal areas of signal intensity in neurofibromatosis type 1(NF1). Karnataka Paediatr J. 2025;40:38-9. doi: 10.25259/KPJ_40_2024